What is the best diagnosis?

- A. Chondrosarcoma
- B. Calcifying aponeurotic fibroma
- C. Chondroid syringoma
- D. Chondrodermatitis nodularis helicis
- E. Chordoma

Chondroid Syringoma



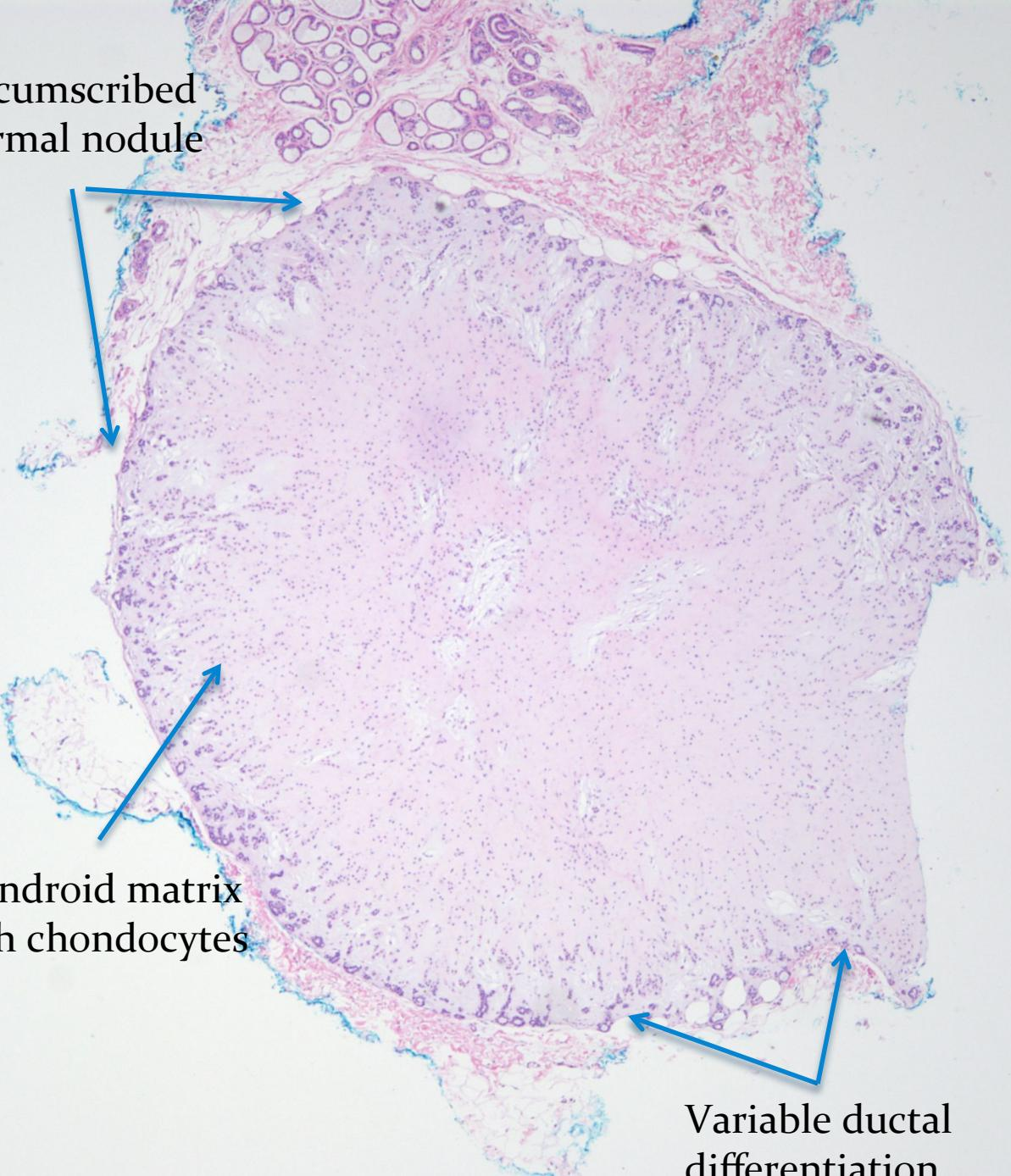

Circumscribed
Dermal nodule

Chondroid matrix
With chondrocytes

Variable ductal
differentiation